Research Article

Ultrasonography for Endotracheal Tube Placement Confirmation in an Emergency Setting - A Prospective Study in a Teritiary Hospital

Dr. A.Srikanth Reddy¹, Dr.Inugala Raj Kumar Reddy², Dr.Polupangu Hima Bindu³

¹professor,Department of Anesthesiology,Chalmeda Anand Rao Institute of Medical Sciences,Bommakal Village,Karimnagar District, Telangana State, India ²assistant Professor,Department of Anesthesiology,Chalmeda Anand Rao Institute of Medical Sciences,Bommakal Village,Karimnagar District, Telangana State, India

³post Graduate Student,Department of Anesthesiology,Chalmeda Anand Rao Institute of Medical Sciences,Bommakal Village,Karimnagar District, Telangana State, India

Correspondence Author- Dr.Polupangu Hima Bindu

Post Graduate Student,Department of Anesthesiology,Chalmeda Anandrao Institute of Medical Sciences,Bommakal Village,Karimnagar District, Telangana State, India

ABSTRACT:

Background: Ultrasonography, clinical methods and capnography are used to confirm the proper placement of endotracheal tube. Ultrasonography was thought to have high sensitivity and specificity and took less when compared with other two methods.

Aims: To compare ultrasonography with the traditional clinical methods and the gold standard quantitative waveform capnography in confirming the proper placement of endotracheal tube.

Materials and Methods: We carried out a prospective cohort study on 120 patients who were indicated for intubation in an emergency department of a tertiary care hospital, Chalmeda Anand Rao Institute of Medical Sciences, Karimnagar, Telangana State, India. The study was carried out from June 2017 to December 2017. The confirmation of endotracheal tube placement was identified by three methods, ultrasonography, quantitative waveform capnography (end-tidal carbon dioxide) and traditional clinical method. The parameters recorded by three methods were confirmation of tube placement and time taken for tube placement.

Results: Out of the 120 intubation attempts, six (5 %) had esophageal intubations. Ultrasonography produced a sensitivity and specificity of diagnosis of 98.63% and 100%, respectively, which was statistically comparable with the other two methods. When the time taken to confirm tube placement was compared, it was found that ultrasonography took significantly less time. The time taken by ultrasonography, waveform capnography and clinical methods was 8.13 ± 1.27 , 17.86 ± 2.34 and 20.13 ± 2.72 seconds respectively.

Conclusion: The endotracheal tube placement was confirmed by ultrasonography with comparable sensitivity and specificity to other two methods i.e. quantitative waveform capnography and clinical methods and it took less time.

Key words : Emergency, Endotracheal tube Capnography, Intubation, Ultrasonography.

Introduction:

A secure airway and effective ventilation are key components of resuscitation. Unrecognized misplacement of endotracheal tube (ETT) can lead to morbidity and mortality. Unrecognized airway accidents such as esophageal intubation tend to occur more in emergency settings, where it is reported as 6%-16%.¹

Many traditional methods, including direct visualization of the vocal cords, observation of chest expansion and chest auscultation, can be used to confirm ETT position, but each of these methods has limitations. Chest auscultation is the most

common method used to confirm ETT placement, but it usually requires interruption of chest compressions during examination. Quantitative waveform capnography is recommended as the gold standard for confirming correct ETT placement in the 2010 American Heart Association (AHA) Guidelines for CPR and Emergency Cardiovascular Care (ECC).²

However, it has some well-known limitations in patients in cardiac arrest, and can be affected by low cardiac output, low

pulmonary flow, airway obstruction, or epinephrine use. Waveform capnography works on the principle of detection of carbon dioxide. This is only possible when there is sufficient pulmonary blood flow. In conditions where pulmonary blood flow is compromised such as massive pulmonary embolism and cardiac arrest, capnography is not reliable.^{3,4}

Ultrasound is a noninvasive, real-time diagnostic tool commonly used during resuscitation. Real-time airway sonographic approaches could enhance physician confidence and decision-making in relation to tracheal tube placement, and may have a role in combination with continuous capnography in patients with an emergency. Ultrasound is emerging in most emergency departments as it is used in point of care imaging for trauma as well for guided interventions. Various studies have shown that ultrasound is a potential method to confirm proper ETT placement.⁵⁻¹⁰

We carried out our study to compare ultrasonography with the traditional clinical methods and the gold standard quantitative waveform capnography in confirming the proper placement of endotracheal tube.

Materials and Methods:

After obtaining clearance from the Institutional Research and Ethics Committee, we carried out a prospective cohort study on 120 consecutive patients who were indicated for emergency intubation in an emergency department of a tertiary care hospital, Chalmeda Anand Rao Institute of Medical Sciences, Karimnagar, Telangana State, India. The study was carried out from June 2017 to December 2017. The confirmation of ETT placement was identified by three methods, ultrasonography, quantitative waveform capnography (end-tidal carbon dioxide) and traditional clinical method and the time taken for the placement was also recorded.

Exclusion Criteria:

- 1. Patients with significant neck pathologies
- 2. Patients with significant lung pathologies

We followed the methodology of **Thomas VK et al** (**2017**).¹¹ Tracheal sonography was performed using a SonoSite M-Turbo linear probe (13-6 MHz). A Philips M-20 monitor with a mainstream ETCO 2 analyzer was used for capnography. The parameters recorded by three methods were confirmation and time taken for tube placement. Intubation was performed as per the standard hospital protocol which includes confirmation by quantitative waveform capnography and clinical methods looking for bilateral chest rise and 5- point auscultation. The tube was deemed as endotracheal if a typical square waveform capnography was observed along with detection of carbon dioxide of more than 4 mmHg after five breaths.

The sonographer identified the placement of tube as tracheal or esophageal as follows:

- 1. Tracheal intubation if only one air-mucosal (A-M) interface with reverberation artifact and posterior shadowing was observed
- 2. Esophageal intubation if two A-M interfaces posterior shadowing were noted, which is called a double tract sign.

Results:

From the history and the standard proforma designed by us, we could obtain the following demographic data. Among the 120 patients who underwent intubation,

- 1. 66 were males and 54 were females, with a ratio of 1.22 :1.
- 2. The mean age was 48.63 ± 18.03 years.
- 3. In majority of cases, the indication for intubation was for airway protection (66.66%), followed by respiratory failure (20%) and for hemodynamic instability (13.34%) (Table 1 and Graph 1).
- 4. 95% were tracheal and 5% were esophageal.
- 5. Tracheal ultrasonography correctly detected all 5% of esophageal intubations but misinterpreted 1% of tracheal intubations as esophageal.

Table 1: Indications for Airway Protection

Indication	Number	Percentage
Airway Protection	80	66.66
Respiratory Failure	24	20
Hemodynamic	16	13.34
Instability		

Graph 1: Indications for Airway Protection

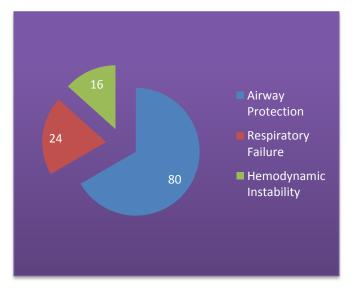

The sensitivity, specificity, positive predictive value, and negative predictive value of the ultrasound method are shown in Table 2.

	Sensitivit	Specificity	Positive	Negative
	У		Predictive	Predictiv
			Value	e Value
USG Vs	98.84	100 %	100 %	70.63
Clinical				
USG Vs	98.84	100 %	100 %	70.63
ETCO2				

The sensitivity of the ultrasonography technique was compared with that of the other two modalities using McNemar test (two tail) which showed statistically insignificant difference between the groups (P = 0.52).

When the operating time of the three methods was compared ultrasonography method took significantly less time compared to clinical and waveform capnography (Table 3 and Graph 2:Student's *t*-test P < 0.001).

Table	3:Time	taken	bv	three	methods
Lanc	J. I mit	unun	v,	unice	memous

Method	Mean Time In Seconds	Standard Deviation
Ultrasonography	8.13	1.27
Clinical Method	17.86	2.34
Capnography	20.13	2.72

Graph 2: Time taken by three methods

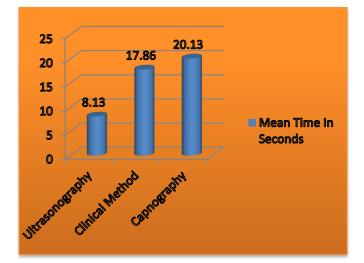

Discussion:

Numerous studies have compared methods used for distinguishing between endotracheal and esophageal placement of the tube. Visual confirmation during laryngoscopy, expansion of the chest wall during ventilation, auscultatory method, capnography, and chest X-ray are modalities currently used in practice. These techniques vary in their degree of accuracy.^{12, 13}

Generally accuracy of any method or technique is expressed in the terms of its sensitivity and specificity.¹⁴ Basically the detection of proper placement of ETT has been reliant on the skill of airway specialist's in visualizing the vocal cords and also on clinical methods that see for equal air entry on both lungs. However in many instances the vocal cords may not be visualized, especially in difficult airway and emergency conditions. Hence newer methods have been designed to predict to detect the proper placement of ETT. Several methods have been developed, but still none of the methods has proved to be 100% reliable in differentiating between tracheal and esophageal intubations.¹⁵

The Advanced Cardiac Life Support (ACLS) 2015, recommended many techniques for detection of proper ETT placement including ultrasonography by placing a transducer

transversely on the anterior part of the neck above the suprasternal notch. Apart from this the lung sliding sign on ultrasound of the thoracic cavity can recognize movement of the lung. It may also help in detecting endobronchial intubation.¹⁶

The other method of detection of ETT placement considered as gold standard by few specialists, Quantitative waveform capnography is not commonly available in EDs.¹⁷

American National Emergency Airway Registry survey reported that 77% of physicians in their series reported the availability of colorimetric ETCO 2 detectors, with only 25% of them using continuous quantitative capnography. Therefore there was a necessity of a different confirmation technique with easily available equipment in emergency departments. Ultrasound is frequently used in EDs for purposes like focused intensive care echocardiography, focused assessment of sonography in trauma, and for vascular access. Recently USG is being used in ED for the confirmation of proper ETT placement.¹⁸⁻²⁰

The advantages of USG to confirm ETT placement are^{21, 22}

- 1. Portability and repeatability
- 2. High sensitivity and specificity
- 3. Ultrasonographic images are not affected by low pulmonary blood flow as compared to capnography.
- 4. Tracheal ultrasound detects esophageal intubation even before ventilating the patient, which prevents unnecessary forced ventilation to the stomach and its associated complications.

The two main objectives of our study were

- 1. The sensitivity and specificity of ultrasonography compared with the traditional clinical methods and the gold standard quantitative waveform capnography.
- 2. The time taken for each method to confirm tube placement in an emergency setting.

Using ultrasonography, ETT placement can be confirmed using tracheal, lung, or diaphragmatic scanning, but till date very few studies have been carried out to compare the accuracy of different sonographic features. We carried our study by using tracheal sonography which is the most common ultrasound modality used for the same. Studies have shown that transtracheal ultrasound has a sensitivity of 95.7%-100% and a specificity of 96.3%-100% in identifying ETT placement.²³⁻²⁶

We found esophageal intubations in six cases (5%). Our findings are in accordance with previous similar studies.^{7, 27} Tracheal ultrasonography had detected 10% or more esophageal intubations with a high sensitivity and specificity in earlier studies.^{8, 28-30}

Few other studies used different methods to confirm ETT placement. **Hosseini JS** et al (2013) used diaphragmatic movement to confirm tube placement and found 21% esophageal intubation, with a lower sensitivity (91.7%) and

specificity (95.6%).8

Goksu E et al (2010) and **Ma G** et al (2007) using cadaveric models had higher esophageal intubation rates of 37%-50%. This lower rates of sensitivity and specificity might be due to the inexperience of operators being residents with less than 12 months.^{23, 31}

Weaver B et al (2006) had sensitivity and specificity of 100%. The high sensitivity and specificity was most likely due to the fact that the operators were qualified emergency medicine physicians and the study was conducted in a planned laboratory setting.³²

One of the most important criteria to be considered while confirming ETT intubation is the time required. Transtracheal ultrasound can be used for verification while the intubation is being performed or upon completion. It was found that real-time sonographic imaging during intubation had higher sensitivity for detection of esophageal intubation than post-intubation scanning.²³⁻²⁶

It was found that USG confirmation took less time than ETO2 as for capnography, the patient's lungs must be ventilated five times for confirmation. Several studies reported that the time required to perform transtracheal ultrasound ranged from 5 to 45 seconds.^{25, 26}

Pfeiffer et al (2011) compared timeliness of ultrasound with that of capnography and found that the median verification time with ultrasound was significantly shorter than with capnography.³³

Conclusion:

In our study we found that ultrasonography, end-tidal capnography and conventional clinical methods have comparable sensitivity and specificity in identifying tracheal or esophageal position of ETT. But USG detected the tube placement faster than the other two methods, the time difference being statistically significant, hence has clinical importance. We recommend multi-centric trials with larger patient samples to confirm our findings before the routine use of this modality.

References

- Schwartz DE, Matthay MA, Cohen NH. Death and other complications of emergency airway management in critically ill adults. A prospective investigation of 297 tracheal intubations. Anesthesiology. 1995;82:367–76.
- Neumar RW, Otto CW, Link MS, et al. Part 8: adult advanced cardiovascular life support: 2010 American Heart Association Guidelines for Cardiopulmonary Resuscitation and Emergency Cardiovascular Care. Part 8. 1: adjuncts for airway control and ventilation. Circulation 2010;122:S729e35.
- 3. Takeda T, Tanigawa K, Tanaka H, et al. The assessment of three methods to verify tracheal tube placement in the emergency setting. Resuscitation 2003;56:153e7.

- 4. Cook TM, Nolan JP. Use of capnography to confirm correct tracheal intubation during cardiac arrest. Anaesthesia. 2011;66:1183–4.
- Sustic A. Role of ultrasound in the airway management of critically ill patients. Crit Care Med. 2007;35(5 Suppl):S173–7.
- Galicinao J, Bush AJ, Godambe SA. Use of bedside ultrasonography for endotracheal tube placement in pediatric patients: A feasibility study. Pediatrics. 2007;120:1297–303.
- Chou HC, Chong KM, Sim SS, Ma MH, Liu SH, Chen NC, et al. Real-time tracheal ultrasonography for confirmation of endotracheal tube placement during cardiopulmonary

resuscitation. Resuscitation. 2013;84:1708-12.

- Hosseini JS, Talebian MT, Ghafari MH, Eslami V. Secondary confirmation of endotracheal tube position by diaphragm motion in right subcostal ultrasound view. Int J Crit Illn Inj Sci. 2013;3:113–7.
- Lyon M, Walton P, Bhalla V, Shiver SA. Ultrasound detection of the sliding lung sign by prehospital critical care providers. Am J Emerg Med. 2012;30:485–8.
- 10. Zechner PM, Breitkreutz R. Ultrasound instead of capnometry for confirming tracheal tube placement in an emergency? Resuscitation 2011;82:1259e61.
- 11. Thomas VK, Paul C, Rajeev PC, Palatty BU. Reliability of ultrasonography in confirming endotracheal tube placement in an emergency setting. Indian J Crit Care Med 2017;21:257-61.
- 12. Grmec S. Comparison of three different methods to confirm tracheal tube placement in emergency intubation. Intensive Care Med. 2002;28:701–4.
- Raphael DT, Benbassat M, Arnaudov D, Bohorquez A, Nasseri B. Validation study of two-microphone acoustic reflectometry for determination of breathing tube placement in 200 adult patients. J Am Soc Anesthesiol. 2002;97:1371–7.
- Blaivas M, Tsung JW. Point-of-care sonographic detection of left endobronchial main stem intubation and obstruction versus endotracheal intubation. J Ultrasound Med. 2008;27:785–9.
- Williamson JA, Webb RK, Szekely S, Gillies ER, Dreosti AV. The Australian Incident Monitoring Study. Difficult intubation: An analysis of 2000 incident reports. Anaesth Intensive Care. 1993;21:602–7.
- Sim SS, Lien WC, Chou HC, Chong KM, Liu SH, Wang CH, et al. Ultrasonographic lung sliding sign in confirming proper endotracheal intubation during emergency intubation. Resuscitation. 2012;83:307–12.
- Deiorio NM. Continuous end-tidal carbon dioxide monitoring for confirmation of endotracheal tube placement is neither widely available nor consistently applied by emergency physicians. Emerg Med J. 2005;22:490–3.
- Wayne MA, Slovis CM, Pirrallo RG. Management of difficult airways in the field. Prehosp Emerg Care. 1999;3:290–6.

- Price S, Via G, Sloth E, Guarracino F, Breitkreutz R, Catena E, et al. Echocardiography practice, training and accreditation in the intensive care: Document for the World Interactive Network Focused on Critical Ultrasound (WINFOCUS) Cardiovasc Ultrasound. 2008;6:49.
- Brenchley J, Walker A, Sloan JP, Hassan TB, Venables H. Evaluation of focussed assessment with sonography in trauma (FAST) by UK emergency physicians. Emerg Med J. 2006;23:446–8.
- 21. Maecken T, Grau T. Ultrasound imaging in vascular access. Crit Care Med. 2007;35(5 Suppl):S178–85.
- Arntfield RT, Millington SJ. Point of care cardiac ultrasound applications in the emergency department and Intensive Care Unit – A review. Curr Cardiol Rev. 2012;8:98–108.
- 23. Ma G, Davis DP, Schmitt J, Vilke GM, Chan TC, Hayden SR. The sensitivity and specificity of transcricothyroid ultrasonography to confirm endotracheal tube placement in a cadaver model. J Emerg Med. 2007;32:405–7.
- 24. Das SK, Choupoo NS, Haldar R, Lahkar A. Transtracheal ultrasound for verification of endotracheal tube placement: A systematic review and meta-analysis. Can J Anaesth. 2015;62:413–23.
- 25. Hoffmann B, Gullett JP, Hill HF, Fuller D, Westergaard MC, Hosek WT, et al. Bedside ultrasound of the neck confirms endotracheal tube position in emergency intubations. Ultraschall Med. 2014;35:451–8.
- Sun JT, Chou HC, Sim SS, Chong KM, Ma MHM, Wang HP, et al. Ultrasonography for proper endotracheal tube placement confirmation in out-of-hospital cardiac arrest patients: Two-center experience. J Med Ultrasound. 2014;22:83–7.
- 27. Adi O, Chuan TW, Rishya M. A feasibility study on bedside upper airway ultrasonography compared to waveform capnography for verifying endotracheal tube location after intubation. Crit Ultrasound J. 2013;5:7.
- Abbasi S, Farsi D, Zare MA, Hajimohammadi M, Rezai M, Hafezimoghadam P. Direct ultrasound methods: A confirmatory technique for proper endotracheal intubation in the emergency department. Eur J Emerg Med. 2015;22:10–6.
- 29. Park SC, Ryu JH, Yeom SR, Jeong JW, Cho SJ. Confirmation of endotracheal intubation by combined ultrasonographic methods in the emergency department. Emerg Med Australas. 2009;21:293–7.
- Milling TJ, Jones M, Khan T, Tad-y D, Melniker LA, Bove J, et al. Transtracheal 2-d ultrasound for identification of esophageal intubation. J Emerg Med. 2007;32:409–14.
- Goksu E, Sayraç V, Oktay C, Kartal M, Akcimen M. How stylet use can effect confirmation of endotracheal tube position using ultrasound. Am J Emerg Med. 2010;28:32–6.
- 32. Weaver B, Lyon M, Blaivas M. Confirmation of endotracheal tube placement after intubation using the

ultrasound sliding lung sign. Acad Emerg Med. 2006;13:239–44.

33. Pfeiffer P, Rudolph SS, Borglum J, Isbye DL. Temporal comparison of ultrasound vs. auscultation and capnography in verification of endotracheal tube placement. Acta Anaesthesiol Scand. 2011;55:1190–5.