

Valley International Journals

Open Access Journal

New Thinking New Innovation

International Journal of Medical Science and Clinical Inventions

Volume 2 issue 06 2015 page no. 1020-1031 ISSN: 2348-991X Available Online At: http://valleyinternational.net/index.php/our-jou/ijmsci

Cadaveric Study of Morphological Variations in the human liver and its Clinical importance.

Dr.S.Saritha*, Dr. Ramani** Dr. Nagajyothi **Dr. Yesender***
Professor&HOD *, Assistant Professor** Associate professor***.

Department of Anatomy.KAMSRC (Medical College)L.B.Nagar; Hyderabad;INDIA.

Correspondence author-Dr.S. SARITHA: Email address: kmr.saritha@gmail.com

Abstract

Liver is the largest gland in the body and rarely shows variations. It occupies a substantial portion of upper abdominal cavity. Most common morphological variations of liver are irregularities in the form, shape, and presence of number of accessory lobes, accessory fissures or abnormal ligaments. The exact origin of accessory lobes of liver in man is unknown and may stimulate tumours. Accessory fissure may mimic internal trauma at the post-mortem study. Rare abnormalities are atrophy or complete absence of one of the lobes. The developmental anomalies of liver may cause confusion to clinician during procedures like biopsy, transplantation & other important surgical or radiological procedures. Knowledge and awareness of these anomalies is useful to the clinician to rule out diseases, surgeons during segmental resection of liver and radiologist when interpreting liver radiologic findings. The aimof the present studycomprises a systematic analysis of the anatomical variations exhibited by 50 formalinised and glycerinated adult human livers collected from department of Anatomy, KAMSRC(Hyderabad) &KIMS(Narketpally).

<u>Results & conclusion:</u> Wefound accessory liver lobes in 8 cadavers (16%), accessory fissuresin 15 cases (30%). There is also abnormal connection between left lobe and quadrate lobe in 2 cases (4%) and other morphological variations were also present.

Detailed knowledge of anatomical variations in the human liver could be valuable in improving diagnostic procedures and in attaining a better understanding of pathological conditions associated with some liver diseases Hence we undertook this comprehensive study to note important accessory lobes and fissures and other abnormalities in liver.

Key words: liver, accessory lobes, accessory fissures, morphology& variations.

Introduction

The liver is the second largest single organ in the human body after skin with mass of around 1.5kg in average adult. Gross anatomy of the liver divided into four lobes and eight segments. The Falciform ligament on the anterior surface divides the organ into the right &left anatomical lobes. Two additional lobes are seen on visceral surface, superiorlyCaudate lobe & inferiorly Quadrate lobe

divided by ligamentum Venosum & ligamentum teres. In most cases the accessory lobes are found in infra hepatic position. Riedel's lobe is the best known example of a sessile accessory lobe. 1

The liver is responsible for a wide range of vital functions including blood detoxification and purification, synthesis of plasma proteins, production of bile, metabolism of carbohydrates, fats & proteins. In man the Liver is essential for survival, no artificial organ or equipment has

capacity to compensate for absence of liver function.²

Abnormalities of liver are rare inspite of its complex development. Common abnormalities are irregularities in form, one or more accessory lobes or fissures. The variations have been observed in human liver and have classified as congenital or acquired.

A sound knowledge of normal & variant liver is a prerequisite for safe surgical approaches& diagnostic imaging. A presence of abnormal liver has to be kept in mind when an unexplained abdominal mass is encountered.

The current study was undertaken to investigate the type & frequency of morphological variations in cadaveric Livers available from the department of anatomy, KAMSRC and KIMS. The result of this analysis, in liver, presenting with additional morphological changes have been identified, described and photographed in detail.

Materials& methods

The 50 liver specimens available in the Anatomy department of KAMSRC&KIMS constituted the study material. The 50 formalin fixed adult livers were dissected during human cadaveric dissection classes for IMBBSmedical students over period of 5 years.

The embalmed liver lobes that is right lobe, left lobe, caudate lobe & quadrate lobe

were studied in detail for presence of accessory lobes and accessory fissures.

Specimens were photographed, the findings were appropriately documented.

<u>Inclusion criteria:</u> age between 20-70 years, weight between 1.2- 2kg. Intact liver specimens with normal anatomical features.

Exclusion criteria: age below 20 years, specimens with cirrhotic liver.

Observation & Results

Total number of livers studied was 50

Table 1: Showing the incidence of liver morphology types and variations from organ collection at KAMSRC&KIMS

S.NO	Characteristic features	No .of examples	Percentage		
1.	Normal liver	33/50	66%		
			00%		
2.	Hypotrophy of left lobe with deep				
	impressions on costal surface	2	4%		
3.	Transverse liver with large left	t2	4%		
	lobe				
4.	Liver with lingual process of left	t2	4%		
	lobe				
5.	Liver with lingular process of right	t1	2%		
	lobe(Rediel's lobe)				
6.	Liver with deep renal	13	6%		
	impressions& corset constriction				
	•				
7.	Liver with diaphragmatic	22	4%		
	impressions				
8.	Liver with accessory lobes	8	16%		
9.	Liver with Accessory fissures	15	30%		
7.	Livel with Accessory fissures	13	30 /0		

10.	Pons Hepatis- Left lobe connected 2	4%
	to quadrate lobe	
11.	Narrow (ill-defined) quadrate lobe1	2%
12	Total Number of Variation in 17/50	34%
	livers	

Table 2: Showing the incidence of accessory lobes & accessory fissures in various lobes of Liver

S.NO	Type of variations	Accessory lobes & %	Accessory fissures & %
1.	Right lobe	1 specimen (2%)	8specimen (16%)
2.	Left lobes	-	1specimen (2%)
3.	Caudate lobe	2 specimens (4%)	3specimen (6%)
4.	Quadrate lobe	5specimens (10%)	5specimens (10%)
5.	Superior Ar	nd 1 specimens (2%)	
	Inferior Quadra	te	
	Lobe		

Table 3: Classification of liver according to Netter's 17

Netter type No of specimens

Type 1 -very small left lobe, deep costal (2%) impressions.

Type 2-complete atrophy of left lobe Ni

Type 3-transverse saddle like liver with relatively 2(4%)

large left lobe

Type 4- tongue like process of right lobe(Reidel's 1(2%)

lobe)

Type 5- very deep renal impression & corset3(6%)

constriction

Type 6-diaphragmatic grooves 2(4%)

Observation & Results continued

It was noteworthy that 33 cadaveric livers out of 50 were considered to be anatomically normal, while 17 livers exhibited a range of morphological variations.

Normal surfaces, fissures and borders were observed in 33 livers (66%) andwere without accessory lobes & fissures.

17 liver specimens showedthe following morphological variations

- 1. Accessory fissures in different lobes in 15 livers (30%)-Table 1&2; fig-
- 6,8,9,10,14,16,17,18,19,20, 21 & 24
- 2. Accessory lobes were seen in 8 livers specimens (16%). Table 1& 2,
- **fig** 8,16,19,20,24&26)
- 3. Pons hepatis joining left lobe with quadrate lobe was seen in 2 specimens 4%, table-1, **fig-**11 & 15
- 4. A complete transverse fissure dividing quadrate lobe into superior& inferior lobes(**fig**–20;table-2) was seen in 1specimen(2%), while mini accessory quadrate lobe was seen in 1specimen2%.(**fig**--20)
- 5. Elongation of left lobe(lingular process)was observed in 2 cases.(table-1; **fig-**12 &13.
- 6. One specimen showed the presence of Reidel's lobe, where right lobe extended downward to right of cystic notch.(table-1 &3; **fig-**3;
- 7. Abnormal **leftlobe L-shape**seen in one specimen with shift of quadrate lobe& fissure for ligamentum teres to the right (**fig-27**) such a case was not reported in the literature.

Two livers presented deep renal impression with corset constriction (table 1 & 3; fig—6&7,

8.Two liver specimens(4%) had deep costal impressions on anterior surface of right lobe(table1&3; fig—1&2.

The liver specimens were classified according to 6 types of liver variations as described by Netter ¹⁷Table 3

These data suggest that there is high incidence of anatomical variation in human liver

Discussion

The liver is known to show lobe and fissure anomalies. In this world of the modern imaging period, it becomes very important to clinician, surgeon and radiologist to have a thorough knowledge of anatomy and commonly occurring variations in liver.

The congenital abnormalities of human liver are rareinspite of its complex developmentand they are rarer than any other organ of the body. The anomalies may be high in society but we do not noticethem, because they are usually asymptomatic.³

They may present in any age group as an accidental findings.

Congenital malformations of liver are irregularities in form or occurrence of one or more lobes. Other includes agenesis of lobes and atrophy of lobes.⁴

The variations in human liver have been classified as congenital or acquired

The Congenital anomalies of liver becategorized into two; due defective to development or due to excessive development. The anomalies are sometimes associated with malformations of other organs like diaphragm.⁵

The embryological basis of anomalies of liver morphology occurs in the course of organogenesis. TheDefective development of left lobe of liver can lead to gastric volvulus whereas defective development of right lobe may progress to portal hypertension.

The excessive development of liver results in formation of <u>accessory lobe</u>which is very rare. The accessory lobes carry risk of torsion or may remain silent in many subjects.

The accessory lobes arise most common from the right lobe & may project in any direction. Most common among them is the Riedel's lobe which descends inferiorly along the right lateral surface as tongue like projection. Riedel's lobe is the best example for excessive development of liver. ⁶

It was described that the hepatic malformations are common in perinatal age groupand liver undergoes reformation postnatal. Accordingly all fissures and lobes of liver should disappear during postnatal. 7.

In the present case Riedel's lobe may be due to defective development.

Multiple hepatic lobes and fissures were common on the under surface of liver opposite to quadrate lobe or left lobeor in he region of gall bladder. 8,

The present study had 5accessory lobes in quadrate lobe (10%)&one specimen had accessory lobe near right border of fossa for gall bladder

Two accessory lobes in caudate lobe, i.e. One liver specimen had withcomplete deep vertical fissure dividing the caudate lobe into duplicated caudate lobes

The accessory fissures are potential sources of diagnostic errors in sonography or CT ⁹

TheMultiple accessory fissures may mimic pathologic macro nodular liver on CT

The Fissure may be associated with diaphragmatic scalloping or eventration on chest film.

Fluid collection in these fissures may mistake for liver cyst, liver abscess or implantation of disseminated tumours cells. The fissures are formed by the invagination of the muscular diaphragm into the liver on the costal surface.

Hussein Muktyazet et al¹⁰ found accessory liver lobes in 6 cadavers(14.6%), atrophy of left lobe in 2 cadavers, accessory fissures in 5 cases (12.1%) and evidence of ectopic liver tissue.

Sato et al¹¹ found incidence ectopic liver lobe and accessory liver lobe in 0.7%, according to him accessory lobes are most commonly found on the undersurface of liver, but also seen on gall bladder. According to him ectopic livers are seen in Hepatogastric ligament, near the umbilicus, adrenal gland, pancreas and thoracic cavity.

Intra thoracic liver lobe was reported by Hansborough & Lipin in 1975^{12}

Joshi et alreported ¹³ notching along inferior border of caudate lobe in 18% of livers, vertical fissure in 30% and prominent papillary process in 32% of livers in their extensive study on lobes and fissures.

Our present study had notching along the inferior border of caudate lobe dividing caudate process and papillary process in 3 specimens(6%), a vertical fissure in one specimen dividing the caudate lobe into two or Duplicate caudate lobes and prominent papillary process in 3 specimens.

Pujari& Deodhare ¹⁴ reported presence of a symptomatic accessory lobe may herniateinto thorax through diaphragm and cause serious problems. He also reported a case of bifid liver presenting with anomalous quadrate and caudate lobes with transverse gall bladder.

Very recently Anjamrooz and Azari reported ¹⁵a case of coexistences of multiple anomalies of hepatobiliary system. Reports on presence of accessory liver sulci, absence of quadrate lobe and fissure for ligamentum teres, gall bladder fossa was broad shifted to left.

Lobar atrophy of the liver due to causes other than liver tumor or liver cirrhosis is a relatively rare pathological condition, and there are only a few reports in the literature.

We report two case of hypotrophy of left lobe of liver (2%) but no case of lobar atrophy except there was one case of small narrow triangular quadrate lobe

<u>Acquired morphology</u>in liver are represented as linguiform lobes, small left lobe, deep renal impression with corset type constriction.

Our study had linguiform lobe of left lobe in two specimens(4%), hypotrophy left lobe in one specimen(2%),hypertrophy of left lobe with transverse saddle shape liver in two specimens(4%)& renal impression with corset type of constriction in three specimens.(6%).

Riedel in 1888described the occasional tongue-like projection of theright lobe of the liver, extending to or below theumbilicus. It has been observed almost exclusively seen in females. Reidel's lobe may extend into the iliac fossa or may extend to below the anterior superior iliac spine. The causes to this condition may be pushing down of right lobe of liver by an enlarging gall bladder, ¹⁶

The present study includes accessory lobes in right lobe one on inferior surface, two in caudate lobe, 5 in quadrate lobe one liver specimen with Rediel's lobe of right lobe of liver & there was no evidence of ectopic liver tissue. Total number of accessory lobesin our study was in 8 liver specimens.

The current study also showed deep diaphragmatic grooves in two liver specimens and 15 accessory fissures in different parts of liver surfaces including caudate lobe & quadrate lobe.

Our study also presented multiple anomalies in one cadaver (fig-27,) which was first of its kind in literature. The liver showed 'L'shaped large left lobe, with the shift of quadrate lobe(shape of foot)& fissure for ligamentum teres to right,

inferior border of quadrate lobe had small accessory lobes, with Riedel's Lobe with accessory fissure and deep renal impression with corset constriction.

Conclusion

Knowledge of variations like atrophy, agenesis, and presence of accessory fissures or lobes, absence of normal fissure or lobe can cause diagnostic error in interpretation for anatomists, radiologists and surgeons. Awareness helps to avoid fatal or serious complications and assist in planning appropriate surgical approaches.

Therefore this work was taken up to enlighten the morphologists, clinicians and embryologists to update the knowledge of morphological variations.

Acknowledgements

All authors are thankful to Department of Anatomy, KAMSRC & KIMS; Hyderabad. Authors of this study also acknowledged to authors, editors, and publishers of all those articles, journals and books from where literature for this article has been reviewed and discussed.

Conflict of interest: Nil

References

- 1. Standring.S. Gray's Anatomy: The Anatomical Basis of Clinical Practice 40th ed. New York: Churchill Livingstone 2008;3441-46.
- 2. GUYTON, CA. and HALL, JH. *Tratado de FisiologiaMédica*. Rio de Janeiro: Elsevier, 2006.
- 3. AKTAN, ZA., SAVAS, R., PINAR, Y. and ARSLAN, O. Lobe and segment anomalies of the liver. Journal of Anatomical Society ofIndia., 2001, vol. 50, n. 1, p. 15
- 4. O. C. Bradley, "A contribution to the morphology and development of the

- mammalian liver," Journal of Anatomy and Physiology, vol. 43, pp. 1–42, 1908. View at Google Scholar
- 5. Daver GB, Bakhshi GD, Patil A, Ellur S, Jain M, DaverNG. Bifid liver in a patient with diaphragmatic hernia. Indian J Gastroenterol. 2005;24(1):27-8
- 6. Champetier J, Yver R, Létoublon C, Vigneau B. Ageneral review of anomalies of hepatic morphologyand their clinical implications. AnatomiaClinica, 1985;7(4):285-299).
- 7. PARKE, WW., SETTLES, HE., BUNGER, PC. and VAN DEMARK, RE. Malformations of the liver: some prenatal and postnatal developmental aspects. Clinical Anatomy, 1996, vol. 9,n. 5, p. 309-316.
- 8. T. S. Cullen, "Accessory lobes of the liver," Archives of Surgery, vol. 11, pp. 718–764, 1925. View at Google Scholar
- 9. Y. H. Auh, W. A. Rubenstein, and K. Zirinsky, "Accessory fissures of the liver: CT and sonographic appearance," American Journal of Roentgenology, vol. 143, no. 3, pp. 565–572, 1984. View at Google Scholar View at Scopus
 - 10. Hussein M, Usman N, Gupta R, Sharma Kr.Morphological variations of liver lobes and itsclinical significance in north Indian population G.J M.M.S. 2013; 1(1):1-5
 - 11.Sato S, Watanabe M, Nagasawa S, Niigaki M, Sakai S, Akagi S (1998) Laproscopic observations of congenital anomalies of the liver. GastrointestEndosc.; 47: 136-140
 - 12Hansborough ET, Lipin RJ.Intrathoracic accessory lobe of the liver. Ann Surg.1975; 145:564-67
 - 13.Joshi SD, Joshi SS, Athavale SA. Some interesting observations on the surface features of the liver and their clinical implications. Singapore Med J 2009;50:715–719.
 - 14.Pujari BD, Deodhare SG. Symptomatic accessory lobeof liver with a review of the literature. Postgrad Med J. 1976; 52:234-36 15.Anjamrooz and Azari Coexistence of multiple anomalies in the hepatobiliary system

Anat Cell Biol. 2012 Mar;45(1):62-5. doi: 10.5115/acb.2012.45.1.62. Epub 2012 Mar 31. 16 Riedel BM. Uber den zungenformigenFortsatzdesrechtenLeberlapp ens und seine pathognostischeBedeutung fur die ErkrankungderGallenblasenebstBemerkungen uber

Gallensteinoperationen.Berlin KlinWschr. 1888;25:577

17.NETTER, FH. *Atlas de Anatomia Humana*. Porto Alegre: Artmed, 2000.

Photographs of liver morphological variations I. Variation in the anterior & superior surface of liver

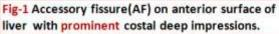

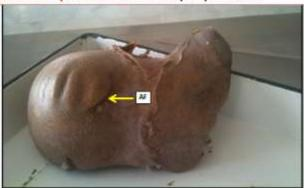







II. VARIARIONS IN THE RIGH	T LOBE OF LIVER	

III .VARIATIONS IN LEFT LOBE	OF LIVER	



IV .VARIATION IN CAUDATE LOBE



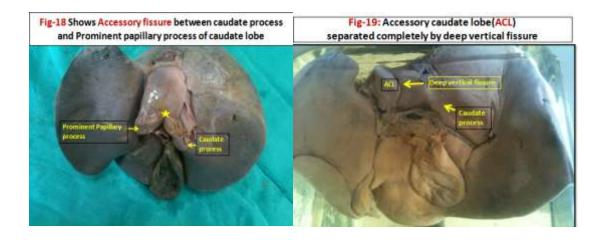

IV. VARIATION IN QUADRATE LOBE

Fig -20 Shows transverse fissure dividing quadrate lobe into superior (SL)& inferior lobe(IL) & presence of small accessory quadrate lobe in the Transverse fissure

Fig-21: Deep vertical Accessory fissure dividing the Quadrate lobe into right triangular part & left quadrangular parts



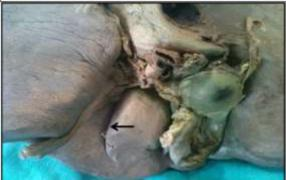

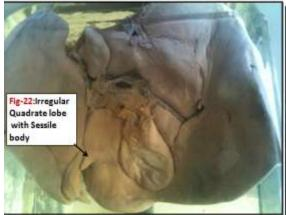

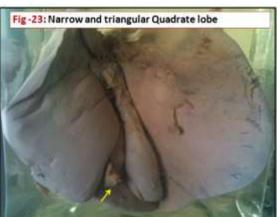

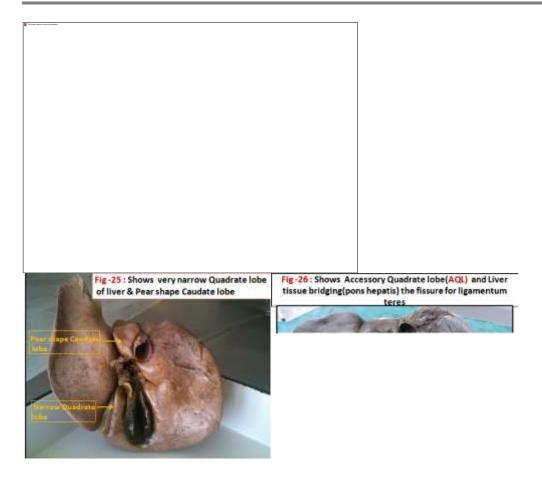

Fig -27:Hypertrophy of left lobe 'L shape' and shift of fissure of ligamentum teres & quadrate lobe(appears like foot) to right, with Riedel's lobe & deep renal impression with corset constriction

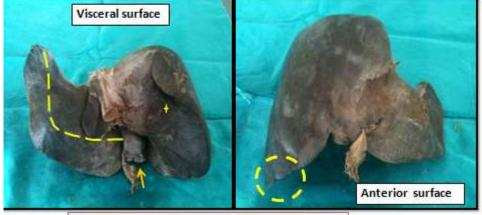

Liver with multiple anomalies