

Valley International Journals

Open Access Journal

International Journal Of Medical Science And Clinical Inventions Volume 2 issue 09 2015 page no. 1317-1321 ISSN: 2348-991X Available Online At: http://valleyinternational.net/index.php/our-jou/ijmsci

Small Cell Carcinoma Of Ovary: A Case Report Dr G Sudhakar M. D (Pathology)¹, Dr A. Ramadevi M. D (OBG)²

¹Associate Professor, Department of pathology, Siddhartha Medical College, Vijayawada Address:Flat no 105,Krishna residency,Ramavarappadu,Vijayawada E-mail: <u>drgsudhakarjournals@gmail.com</u>

> ²gynaecologist & obstetrician, K V Nursing home, Santha pet, Ongole Address:K V Nursing Home,Santhapeta,Ongole,Andra pradesh E-mail: <u>ong.varunvasu@gmail.com</u>

ABSTRACT

Small Cell Carcinoma of ovary is a highly malignant and prognostically poor tumor unique to the ovary. It is an undifferentiated carcinoma occurring in young patients and tumour morphology reveals sheets of anaplastic small cells with extensive necrosis and hemorrhage. Here we report a case of rare and aggressive histological type of ovarian carcinoma.

Key words: Histopathology, Small cell carcinoma, Ovary, Poor prognosis

INTRODUCTION

Small Cell Carcinoma of Ovary is a rare tumour accounts about less than 0.01% of ovarian neoplasms. It was first described in 1975.[1] In 1982 Dickersin et al reported eleven cases. [2] Young et al published retrospective analysis of 150 cases in 1994.[1] Estel R et al identified 80 cases in the literature between 1975 and 2010.[1] It effects young women and usually unilateral in presentation.[1,3,4] It is composed of small cells and considered as highly aggressive tumour with 50% of cases having spread beyond the ovary at the time of diagnosis.[3,5]

CASE REPORT

A 27 year-old female presented with non specific clinical symptoms such as abdominal and pelvic pain along with lethargy, fatigue and weight loss. General and per vaginal examination were unremarkable. Chest X ray was normal. Ultra sonography revealed an ovarian mass on the right side measuring 12x10x12 cm. There was no evidence of any lymph nodal enlargement. Laboratory investigations were normal including CA 125.

Since the patient was young female with solid ovarian mass a provisional clinical diagnosis Carcinoma of Small Cell of Ovary pulmonary/hypercalcemic type was done. Total abdominal hysterectomy and right salpingo oophorectomy was done. On gross examination the ovarian mass of 11x1010 cm, weighed about 650 gm. Cut surface of the tumor was predominantly solid, pale white in color with areas of necrosis, hemorrhage and cystic degeneration [Figure 1].

Microscopically, the tumor was highly cellular showing diffuse growth pattern with small islands, trabeculae, cords and solid areas. Tumor cells were small, round to ovoid in shape with scant cytoplasm and hyper chromatic nuclei [Figure 2]. Few nuclei showed nuclear foldings simulating nuclear grooves. The nucleoli were indistinct. Few mitotic figures were present. There were small cystic spaces lined by mucinous epithelium and occasionally follicle like areas with eosinophilic material seen. Juvenile / adult Granulosa cell tumor, primary carcinoid tumor, lymphoma and Small cell carcinoma of ovary were considered in the differential diagnosis. To differentiate between these tumors a panel of immune marker studies were done. Tumor cells were negative for inhibin, epithelial membrane antigen, chromogranin A, common leukocyte antigen and placental alkaline phosphatase [Figure 3], but were positive for low molecular weight cytokeratin (CAM 5.2) [Figure 4]

We excluded granulosa, carcinoid and Lymphoid tumours since tumour cells were negative for inhibin, chromogranin A and common leucocyte antigen respectively. we considered diagnosis of small cell carcinoma of ovary due to positive staining for low molecular weight cytokeratin (CAM 5.2).

DISCUSSION

Small Cell Carcinoma of Ovary is a rare, highly malignant, undifferentiated carcinoma which can occur in patients of age between 1 to 55 years with a mean of 23.9 years.[1,3] usually it is unilateral in presentation and most of the patients have abdominal swelling or pain related to the tumor.[1,3,4] Hypercalcemia can be seen in 2/3rd of cases.[1] Development of hypercalcemia is unclear although parathyroid hormone related protein has been found in some cases. [6,7]

Histogenesis of small cell carcinoma has not been definitely established. [6,7]. By comparative genomic hybridization and electron microscopy the tumor appeared to be a distinct entity not related to any other ovarian tumors. [6,7]

Small cell carcinomas of the ovary are generally large and predominantly solid, pale white to gray masses with necrosis, hemorrhage and cystic degeneration.[2,6,8] Microscopically tumor cells grow diffusely and may form small islands, trabeculae, cords or follicle like spaces with eosinophilic fluid.[2,4]Cells have scant cytoplasm and nuclei are hyper chromatic with prominent nucleoli.[2,6] Nuclear grooves may be rarely encountered.[2] The present case showed similar histology except for having indistinct nucleoli and having only few mitotic figures. Tumor staging is considered to be the most powerful prognostic factor than mitotic activity.[3,5]

Tumors which can mimic small cell carcinoma are adult/juvenile granulose cell tumour, malignant lymphoma, PNET and primary carcinoid of the ovary. Other tumors that can be considered in the differential diagnosis are metastatic malignant melanoma, alveolar rhabdomyosarcoma, small cell carcinoma of type.[5] Occasionally small cell pulmonary carcinoma with nested growth pattern is misdiagnosed as a dysgerminoma, a tumor with good prognosis, both can be associated with hypercalcemia. [2,3,5]

The tumour cells may show positivity for WT-1 protein and patchy moderate immunostaining for p53 and p16.[3,9]

The tumors most consistently stain for low molecular weight cytokeratin(CAM 5.2) and in a significant proportion of cases stains for calretinin ,CD10 and epithelial membrane antigen (30-75%). [3,4,5] Some cases also stain for vimentin, neuron specific enolase, chromogranin A and CD99. [4,5] Occasional tumors reported PTH related protein parathyroid or hormone staining. [3,5]. Importantly Small cell carcinoma does not stain for inhibin. [3] Lack of staining for inhibin, together with positive staining for cytokeratin and/or epithelial membrane antigen helps to differentiate small cell carcinoma from Juvenile/adult granulosa cell tumor. [9]

In our case, tumor cells were positive to low molecular weight cytokeratin (CAM 5.2) and negative for inhibin, epithelial membrane antigen, chromogranin A, common leukocyte antigen and placental alkaline phosphatase. Based on morphology and the immunohistochemical features this tumor was diagnosed as ovarian small cell carcinoma pulmonary/hypercalcemic type.

Small cell carcinoma is an aggressive tumor and the survival rate is less than 20% and only about 33% of patients with stage IA survive. [3,5,10] Best treatment results in early stage disease have been achieved with a multimodality approach consisting of surgery, combination chemotherapy and radiotherapy.[3,10] Effective treatment of patients with high stage tumors or recurrent disease has not yet been achieved.[3,10]

CONCLUSION:

Small cell carcinoma of ovary is a rare and highly malignant, undifferentiated carcinoma. Histomorphologically It needs to be differentiated from other small cell tumors of ovary in order to assess the prognosis of the patient and in early stage of disease for an aggressive follow up with multimodality therapeutic approach for better survival.

REFERENCES:

1. Estel R, Hackethal A, Kalder M, Munstedt K. Small cell carcinoma of the ovary of the hypercalcaemic type: an analysis of clinical and prognostic aspects of a rare disease on the basis of cases published in the literature. Arch Gynecol Obstet 2011;284:1277-82.

2. Dickersin GR, Kline IW, Scully RE. Small cell carcinoma of the ovary with hypercalcemia: a report of elevan cases. Cancer 1982;49:188–97.

3. Dykgraaf RH, de Jong D, van Veen M, Ewing-Graham PC, Helmerhorst TJ, van der Burg ME. Clinical management of ovarian small-cell carcinoma of the hypercalcemic type: a proposal for conservative surgery in an advanced stage of disease. Int J Gynecol Cancer 2009;19:348-53. 4. Longy M, Toulouse C, Mage P, Chauvergne J, Trojani M. Familial cluster of ovarian small cell carcinoma: a new mendelian entity? J Med Genet 1996;33:333-35.

5. Clement PB. Selected miscellaneous ovarian lesions: small cell carcinomas, mesothelial lesions, mesenchymal and mixed neoplasms, and non-neoplastic lesions. Mod Pathol 2005;18:113–29.

6. Tavassoli FA, Devilee P, editors. World Health Organization Classification of Tumours. Pathology and Genetics of Tumours of the Breast and Female Genital Organs. Lyon: IARC Press; 2003.

7.Chen L, Dinh TA, Haque A. Small cell carcinoma of the ovary with hypercalcemia and ectopic parathyroid hormone production. Arch Pathol Lab Med 2005;129:531–33.

8. Chakraborthy J, Biswas S, Sanyal S, Mukherjee C, Chaudhuri MK. Small cell carcinoma of ovary: a rare pathology. Indian J Pathol Microbiol 2007;50:322-24.

9. McCluggage WG. Ovarian neoplasms composed of small round cells: a review. Adv Anat Pathol 2004;11:288–96.

10.Harrison ML, Hoskins P, du Bois A, Quinn M, Rustin GJ, Ledermann JA et al. Small cell of the ovary, hypercalcemic type – analysis of combined experience and recommendation for management. A GCIG study. Gynecol Oncol 2006;100:233-38.

Figure Legends

Figure 1: Gross photograph of small cell carcinoma of ovary, cut surface showing predominantly solid, pale white with areas of necrosis and cystic degeneration.

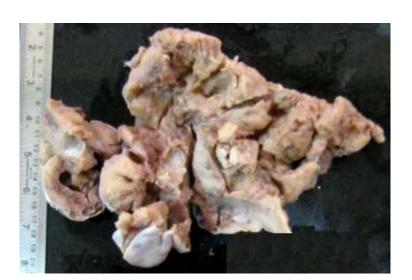

Figure 2 : a, Tumor cells were small, round to ovoid with scanty cytoplasm and hyper chromatic nuclei .(H&E stain,200x).

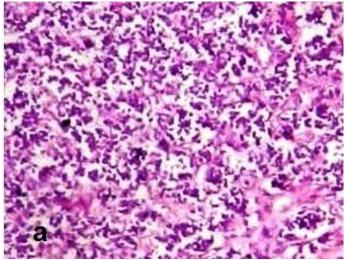

Figure 3: Immunohistochemical staining of the tumor cells showing negativity for inhibin (a), epithelial membrane antigen (b), chromogranin (c), commonleukocyte antigen (d) and placental alkaline phosphatase (e).(400x).

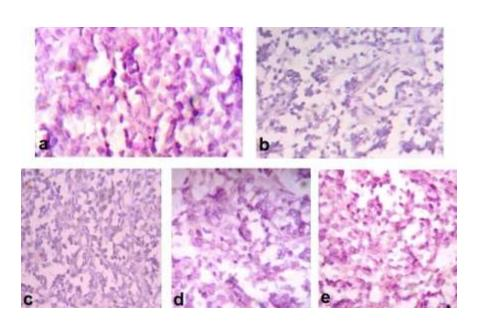

Figure 4 : Immunohistochemical staining of the tumor cells showing positivity for Low molecular weight Cytokeratin(CAM 5.2). (Low Power).

