

Case report: catamenial pneumothorax

Authors:

Shawn Zhenhui Lee, MBBS, Mackay Base Hospital

Mohammed Tousif Syed, MBBS, Mackay Base Hospital

Pranav Kumar, FRACP, Mackay Base Hospital

Abstract:

Primary spontaneous pneumothorax is defined as the presence of air in the pleural space with no precipitating cause and is four times less likely to occur in women than in men^{1,2}. Common causes for spontaneous pneumothorax in females include: interstitial pneumonia, primary lung cancer and lung metastasis, and asthma³. An uncommon cause for secondary spontaneous pneumothorax is catamenial pneumothorax, which is associated with thoracic endometriosis. The word “catamenial” is derived from the greek word “katamenios” meaning monthly recurrence.⁴ Catamenial pneumothorax refers to recurrent spontaneous pneumothorax during menstruation in the absence of concomitant respiratory disease⁵.

Introduction:

Catamenial pneumothorax, defined as a spontaneous pneumothorax that occurs within 72 hours before or after the onset of menstruation, is rare and accounts for only 3-6% of female pneumothorax^{3,6}. It was first identified in 1972 and it affects women in their reproductive years and most commonly has a right-sided predisposition⁷. In this article, we report the unusual presentation of right-sided catamenial pneumothorax.

Case report:

A 27-year-old female, with a past history of endometriosis and an ex-smoker, presented to a secondary hospital with recurring complaints of right-sided chest pain and shortness of breath, which occurred during her menstruation over a 6-months duration.

During her first admission to the hospital, she was haemodynamically stable with an oxygen saturation of 99% in room air. A chest roentgenology was performed and it revealed a moderate sized spontaneous pneumothorax. She had an uneventful recovery, following pigtail drain insertion under local anesthetic and incentive spirometry exercises.

She was followed up in outpatient clinic where her outpatient CT scan depicted three confluent nodular densities measuring 7mm in total in the lateral basal segment of her right lower lung with otherwise normal-looking lung appearance (Image 1A). 5 months later, she developed her second unprovoked spontaneous pneumothorax, at the start of her menstrual cycle, which self-resolved.

She represented to the hospital six months later with a similar presentation and radiographic diagnosis of right spontaneous pneumothorax on CXR (Image 1B). This was managed with a chest drain insertion. An MRI scan showed small areas of enhancement over the right diaphragmatic pleura with areas of low intensity in pleural fluid in T2-weighted sequence confirming our suspicion of diaphragmatic endometriosis and associated blood products (Image 1C, D). Following discussion with a cardiothoracic surgeon at a tertiary centre, she underwent a video-assisted thoracoscopic surgery and talc pleurodesis. She recovered well and was discharged 5 days later with no complications or recurrence in the ensuing 2 years of follow-up.

Discussion:

Endometriosis is a complex gynecological disease, which affects 5% of the female population⁸. It is defined as ectopic endometrium tissue reacting to hormonal and inflammatory factors in relation to the menstrual cycle⁹. Thoracic endometriosis syndrome (TES) is a rare manifestation of endometriosis and refers to the presence of endometrial tissue in the thoracic cavity¹⁰. It comprises of 4 manifestations: catamenial pneumothorax, catamenial haemothorax, catamenial haemoptysis and lung nodules¹⁰.

Catamenial pneumothorax accounts for 72% of TES¹¹. Its pathophysiology is hypothesized to be a combination of 3 theories: Seeding of endometrial stromal tissue in the diaphragm following dissolving cervical mucus and retrograde air flow during menstruation; Transvascular dissemination of endometrial tissue into the lung with cycling sloughing causing hyperinflation; Increased prostaglandin F2 production from the endometrium causes alveolar constriction and destruction resulting in pneumothorax^{12,13}.

The mean age at time of diagnosis is 35 ± 7 years old¹⁰. It is commonly right-sided, however, there has been previous occurrence on the left or bilateral chest^{12,14,15,16,17}. The diagnosis of catamenial pneumothorax can be a clinical, radiological, surgical or histological^{14,15}.

Most patients present with chest pain and dyspnoea^{10,12,16,18}. The authors propose eliciting the clinical quartet of chest pain, dyspnoea, menstruation onset and a past history of endometriosis. On examination, the patient may be tachypnoeic with reduced oxygen saturation or haemodynamically stable, with a decreased chest expansion and reduced breath sound on the afflicted side^{14,19,20}.

The radiological workup includes: CXR, CT and MRI scans¹⁵ (Table 1). In our patient, the CXR only showed pneumothorax. Her CT scan revealed confluent nodules on the right lung base. Her MRI scan displayed endometrial deposits and blood in the setting of menstruation.

Table 1: Radiological workup of catamenial pneumothorax.

Imaging	Findings
CXR	Pneumothorax ± Ground-glass haze in lung base/pleural
CT scan	Pneumothorax and ground-glass nodular lesion in subpleural location
MRI scan	Pneumothorax and Ground-glass pleural lesion with blood which appears hyperintense on T2-weighted imaging during menstruation

Histopathological findings of catamenial pneumothorax may include: endometrial glands and stroma, haemosiderin-laden macrophages, other inflammatory cells, pulmonary blebs, or fibrosis^{21,22}. Although histological confirmation provides definitive evidence of thoracic endometriosis, endometrial tissue may be absent on histology due to technical difficulties in sampling and the avoidance of diaphragmatic perforation^{22,23,24}.

The approach to managing of catamenial pneumothorax is multi-faceted often involving a respiratory physician, thoracic surgeon, gynaecologist, radiologist and histopathologist^{3,6,10,13,14}. In the first instance of spontaneous pneumothorax in clinically stable patients with small catamenial pneumothorax (<2-3cm on CXR), patients should be observed over ≥ 6 hours period, given high flow oxygen to aid resorption of pleural air, have a repeat CXR prior to discharge, as well as an outpatient appointment in 2-4 weeks²⁵. Moderate-large catamenial pneumothorax requires needle aspiration or chest tube insertion and longer duration of hospital stay¹⁵. Catamenial pneumothorax can also be managed with hormonal therapy, surgical intervention or a combination of both¹⁰.

Hormonal therapy involving gonadotrophin-releasing hormone agonist or progesterone-based oral contraceptive pills work by inhibiting intrinsic gonadotrophic releasing hormone production, blocking oestrogen production, preventing endometrial cell proliferation and its downstream effects. They have been reported to be associated with 0% and 16.7% recurrence rates respectively¹⁰.

Surgical interventions include: resection of lung blebs or endometrial blebs, pleurodesis, pleurectomy, and plication of small diaphragmatic defects²³. Video-assisted bullectomy and talc pleurodesis is the recommended option and is associated with a low recurrence rate of 0-8%^{13,18,27}. The consideration of surgical correction of diaphragmatic defects involving plication or resection with mesh repair is dependent on the size of defect. They are associated with recurrence rates of 40% and 32% respectively¹³. In patients with suspected high risk of recurrence, hormonal suppression should be considered^{24,28}.

Conclusion:

Catamenial pneumothorax is a clinical diagnosis, which should not be missed, in a young female with chest pain during her menstruation. The lack of good history and physical examination findings is a reason behind the under-reporting of these cases in the literature. The management approach to catamenial pneumothorax is multidisciplinary and should be contextualized to the patient.

References:

- 1: Karpathiou G, Peoc'h M. Pleura revisited: From histology and pathophysiology to pathology and molecular biology. *Clin Respir J*. 2019;13(1):3-13.
- 2: Comelli I, Bologna A, Ticinesi A, Magnacavallo A, Comelli D, Meschi T, Cervellin G. Incidence of primary spontaneous pneumothorax is not associated with microclimatic variations. Results of a seven-year survey in a temperate climate area. *Monaldi Arch Chest Dis*. 2017;87(1):793.
- 3: Hiyama N, Sasabuchi Y, Jo T, Hirata T, Osuga Y, Nakajima J, Yasunaga H. The three peaks in age distribution of females with pneumothorax: a nationwide database study in Japan. *Eur J Cardiothorac Surg*. 2018;54(3):572-578.
- 4: Visouli A, Zarogoulidis K, Kougiumtzi I, Huang H, Li Q, Dryllis G, Kioumis I, Pitsiou G, Machariotis N, Kastikogiannis N, Papaiwannou A, Lampaki S, Zaric B, Branislav P, Porpodis K, Zarogoulidis P. Catamenial pneumothorax. *J Thorac Dis*. 2014;6:S448-S460.
- 5: Marjański T, Sowa K, Czapla A, Rzyman W. Catamenial pneumothorax – a review of the literature. *Kardiochir Torakochirurgia Pol*. 2016;13(2):117-121.
- 6: Korom S, Canyurt H, Missbach A, Schneider D, Kurrer MO, Haller U, Keller PJ, Furrer M, Weder W. Catamenial pneumothorax revisited: clinical approach and systematic review of the literature. *J Thorac Cardiovasc Surg*. 2004;128(4):502-8.
- 7: Lillington GA, Mitchell SP, Wood GA. Catamenial pneumothorax. *JAMA*. 1972;219(10):1328-32.
- 8: Vercellini P, Viganò P, Somigliana E, Fedele L. Endometriosis: pathogenesis and treatment. *Nat Rev Endocrinol*. 2014;10(5):261-75.
- 9: Patel BG, Lenk EE, Lebovic DI, Shu Y, Yu J, Taylor RN. Pathogenesis of endometriosis: Interaction between Endocrine and inflammatory pathways. *Best Pract Res Clin Obstet Gynaecol*. 2018;50:50-60.
- 10: Fukuda S, Hirata T, Neriishi K, Nakazawa A, Takamura M, Izumi G, Harada M, Hirota Y, Koga K, Wada-Hiraike O, Fujii T, Osuga Y. Thoracic endometriosis syndrome: Comparison between catamenial pneumothorax or endometriosis-related pneumothorax and catamenial hemoptysis. *Eur J Obstet Gynecol Reprod Biol*. 2018;225:118-123.
- 11: Channabasavaiah A, Joseph J. Thoracic Endometriosis: Revisiting the Association Between Clinical Presentation and Thoracic Pathology Based on Thoracoscopic Findings in 110 Patients. *Medicine (Baltimore)*. 2010 May;89(3):183-8.
- 12: Yoshioka H, Fukui T, Mori S, Usami N, Nagasaka T, Yokoi K. Catamenial pneumothorax in a pregnant patient. *Jpn J Thorac Cardiovasc Surg*. 2005;53(5):280-2.
- 13: Shrestha B, Shrestha S, Peters P, Ura M, Windsor M, Naidoo R. Catamenial Pneumothorax, a Commonly Misdiagnosed Thoracic Condition: Multicentre Experience and Audit of a Small Case Series With Review of the Literature. *Heart Lung Circ*. 2019; <https://doi.org/10.1016/j.hlc.2019.01.012>
- 14: Furuta C, Yano M, Numanami H, Yamaji M, Taguchi R, Haniuda M. Nine cases of catamenial pneumothorax: a report of a single-center experience. *J Thorac Dis*. 2018; 10(8): 4801-4805.
- 15: Maniglio P, Ricciardi E, Meli F, Vitale SG, Noventa M, Vitagliano A, Valenti G, La Rosa VL, Laganà AS, Caserta D. Catamenial pneumothorax caused by thoracic endometriosis. *Radiol Case Rep*. 2017;13(1):81-85.
- 16: Narula N, Ngu S, Avula A, Mansour W, Chalhoub M. Left-sided Catamenial Pneumothorax: A Rare Clinical Entity. *Cureus*. 2018; 10(5): e2567.
- 17: Laws HL, Fox LS, Younger JB. Bilateral Catamenial Pneumothorax. *Arch Surg*. 1977;112(5):627-8.
- 18: Garg V, Gray BM. An unusual case of catamenial pneumothorax. *J Obstet Gynaecol*. 2008;28(3):354-5.
- 19: Mohamed F, Hazwani A, Soo CI, Andrea B. Recurrent spontaneous pneumothorax during pregnancy managed conservatively: a case report. *Med J Malaysia*. 2016;71(2):93-5.
- 20: Junejo SZ, Singh Lubana S, Shina SS, Tuli SS. A Case of Thoracic Endometriosis Syndrome Presenting with Recurrent Catamenial Pneumothorax. *Am J Case Rep*. 2018;19:573-576.
- 21: Ghigna MR, Mercier O, Mussot S, Fabre D, Fadel E, Dorfmueller P, de Montpreville VT. Thoracic endometriosis: clinicopathologic updates and issues about 18 cases from a tertiary referring center.
- 22: Hwang SM, Lee CW, Lee BS, Park JH. Clinical features of thoracic endometriosis: A single center analysis. *Obstet Gynecol Sci*. 2015;58(3):223-231.
- 23: Larraín D, Suárez F, Braun H, Chapochnik J, Diaz L, Rojas I. Thoracic and diaphragmatic endometriosis: Single-institution experience using novel, broadened diagnostic criteria. *J Turk Ger Gynecol Assoc*. 2018;19(3):116-121.
- 24: Pappalardo E, Laungani A, Durieux R, Dekoster G, Limet R. Catamenial Pneumothorax : a Case Report and Review of the Literature. *Acta Chir Belg*. 2007;107(6):695-6. *Ann Diagn Pathol*. 2015;19(5):320-5.

- 25: Wong A, Galiabovitch E, Bhagwat K. Management of primary spontaneous pneumothorax: a review. *ANZ J Surg.* 2019;89(4):303-308.
- 26: Fournel L, Bobbio A, Robin E, Canny-Hamelin E, Alifano M, Regnard JF. Clinical presentation and treatment of catameinal pneumothorax and endometriosis-related pneumothorax. *Expert Rev Respir Med.* 2018:1-6.
- 27: Alifano M, Jablonski C, Kadiri H, Falcoz P, Gompel A, Camilleri-Broet S, Regnard JF. Catamenial and noncatamenial, endometriosis-related or nonendometriosis-related pneumothorax referred for surgery. *Am J Respir Crit Care Med.* 2007;176(10):1048-53.
- 28: Duyos I, López-Carrasco A, Hernández A, Zapardiel I, de Santiago J. Management of thoracic endometriosis: single institution experience. *Eur J Obstet Gynecol Reprod Biol.* 2014;178:56-9.

Images:

Image 1A: CXR - Right sided pneumothorax 2.68cm from the apex of lung.



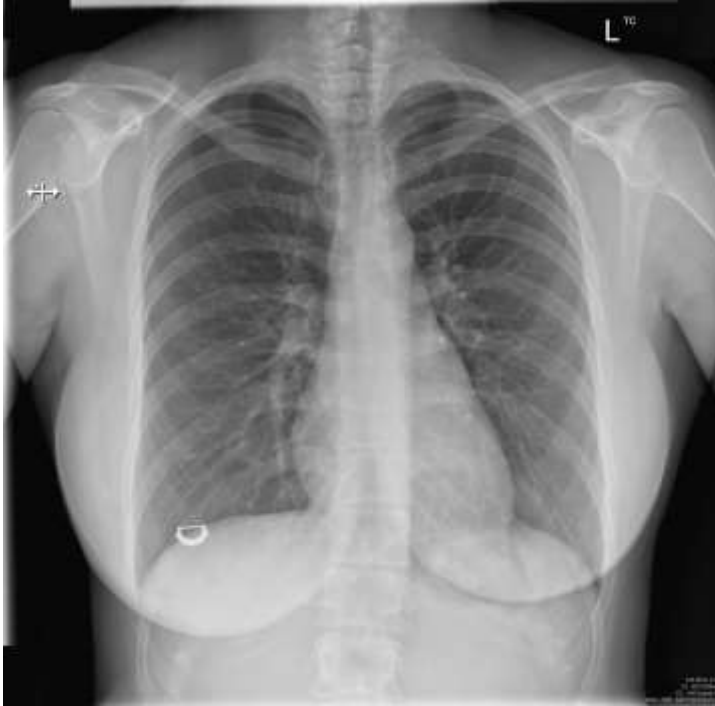

Image 1B: CT Scan - Three small confluent nodular densities visualised in the lateral basal segment of right lung lower lobe together measuring about 7mm. Normal appearance of rest of lung parenchyma otherwise. No pleural effusion, pleural mass lesion, mediastinal lymphadenopathy or mass seen.

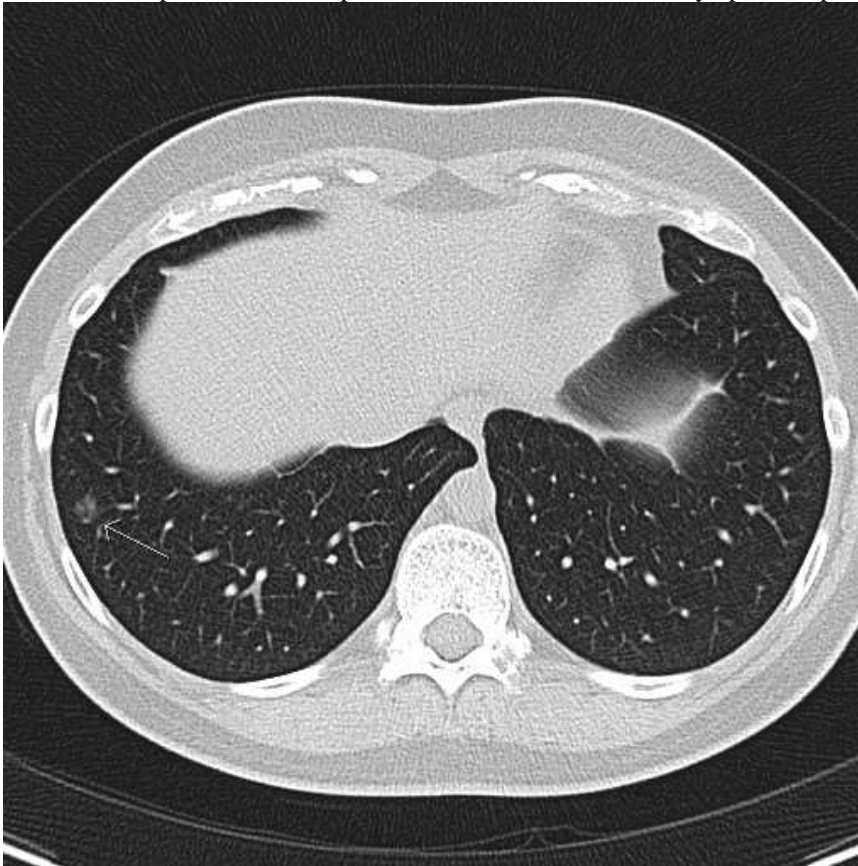

Image 1C & D: MRI Scan (C: Sagittal view, D: Coronal view) - There are small areas of enhancement seen over the right diaphragmatic pleura. Areas of low signal intensity in the pleural fluid is seen

bilaterally in T2W sequence which may represent blood products or is less likely pulsation artefacts. No mediastinal mass lesion visualised.

